[overarm og underarm]



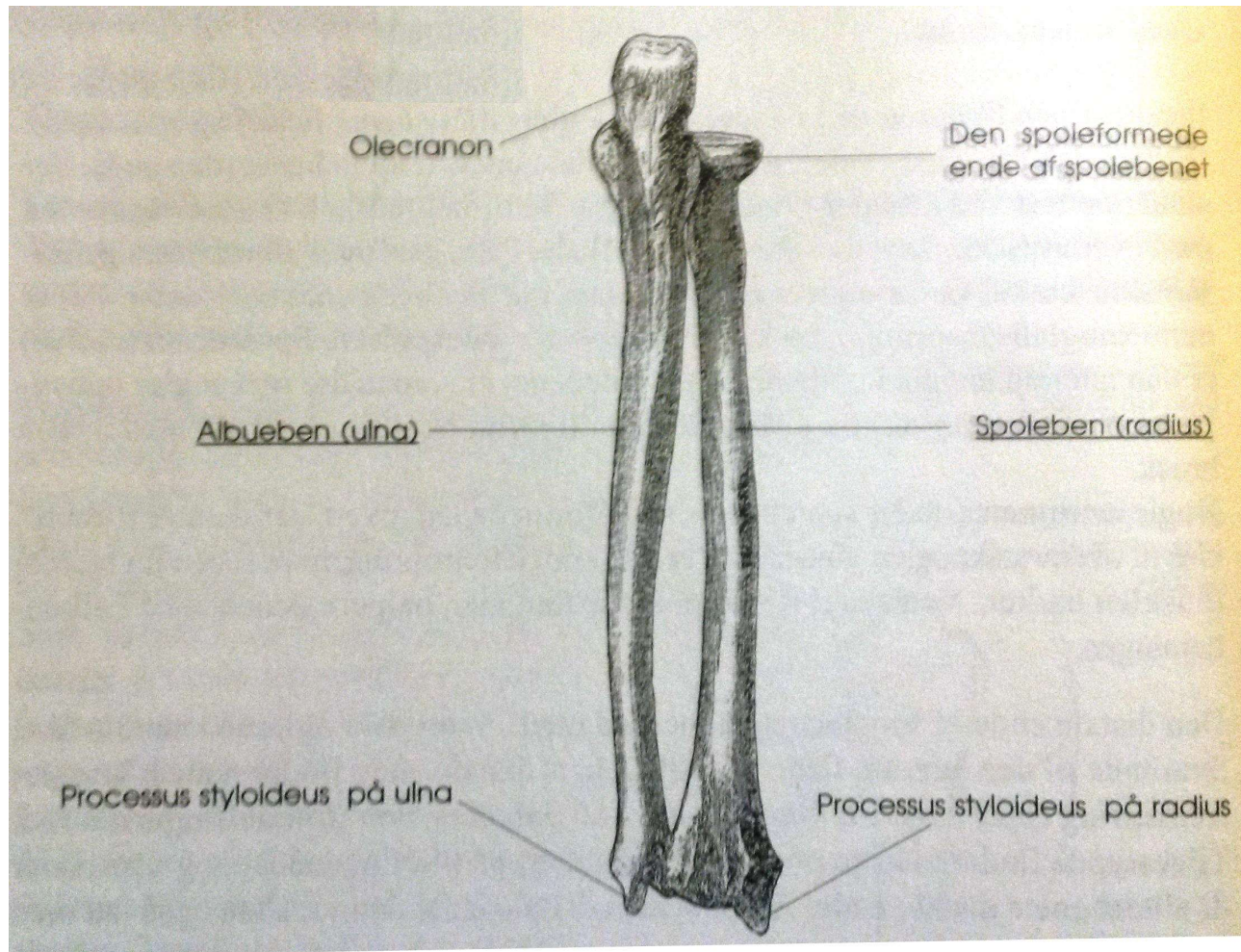

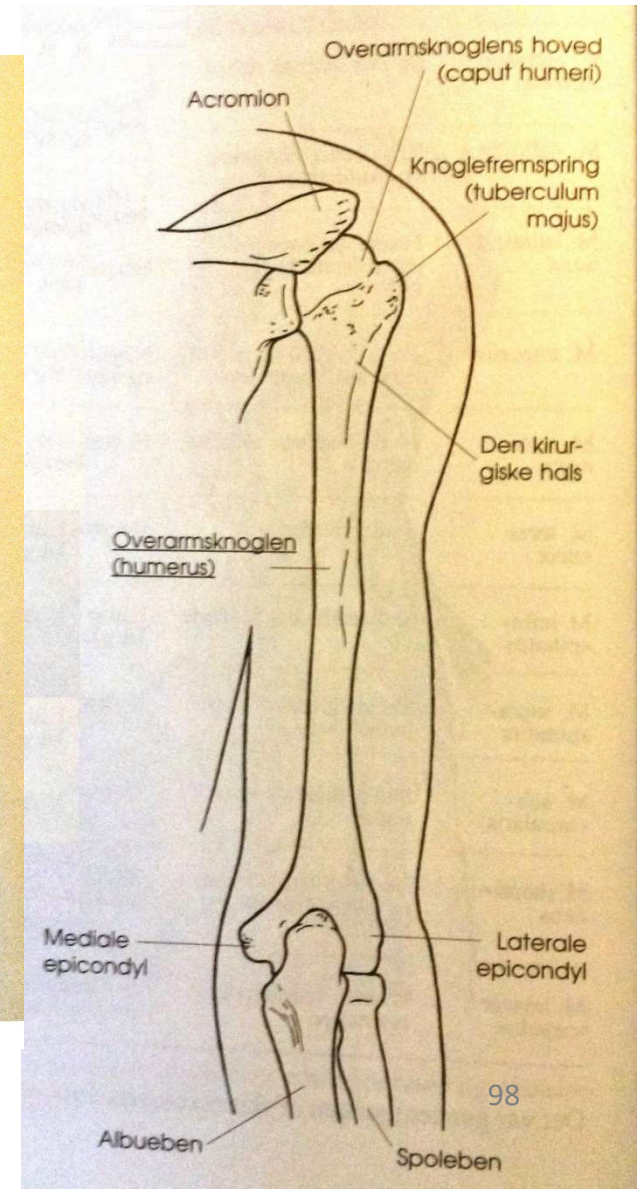

[albueled]



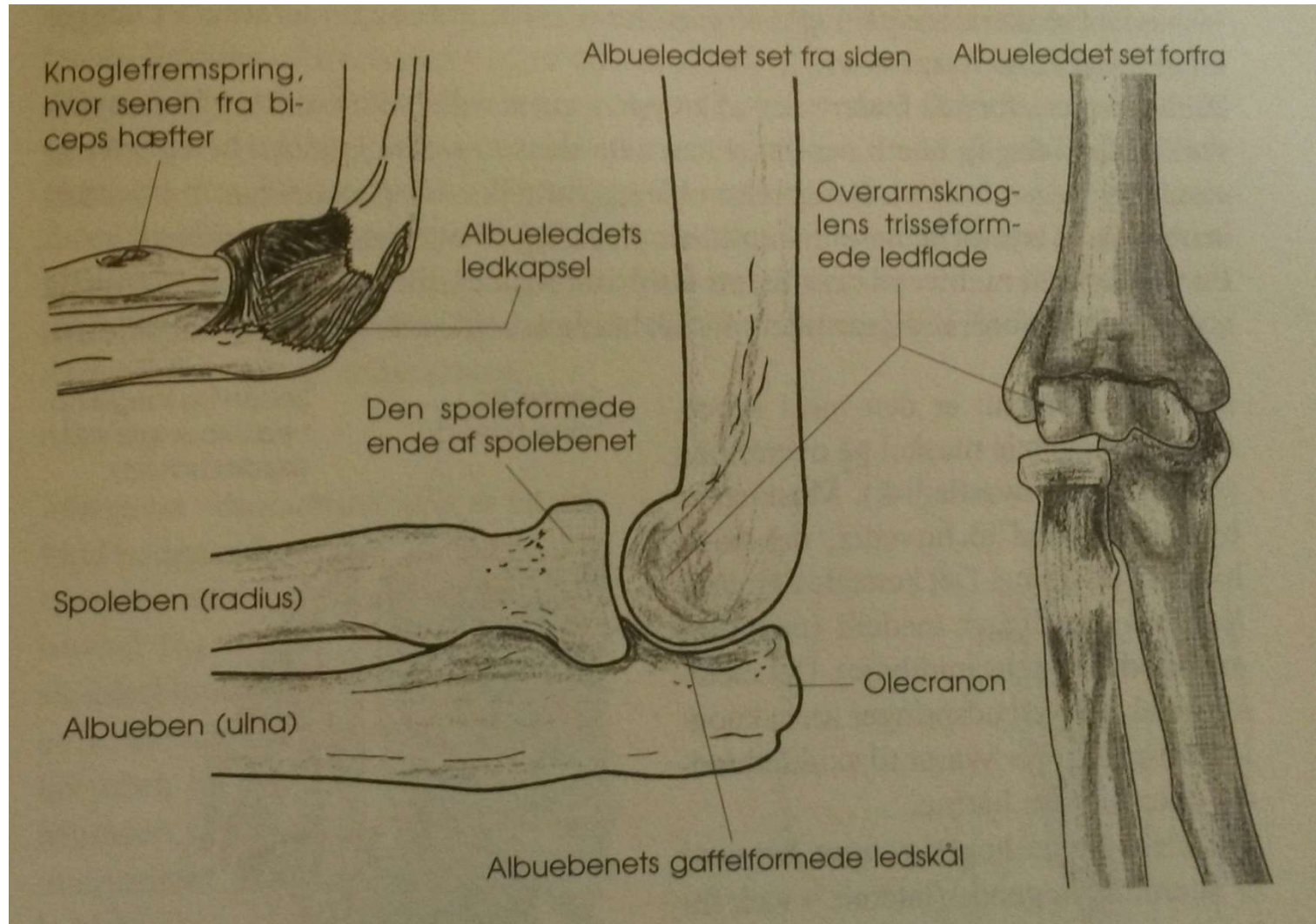

[musculus biceps brachii]



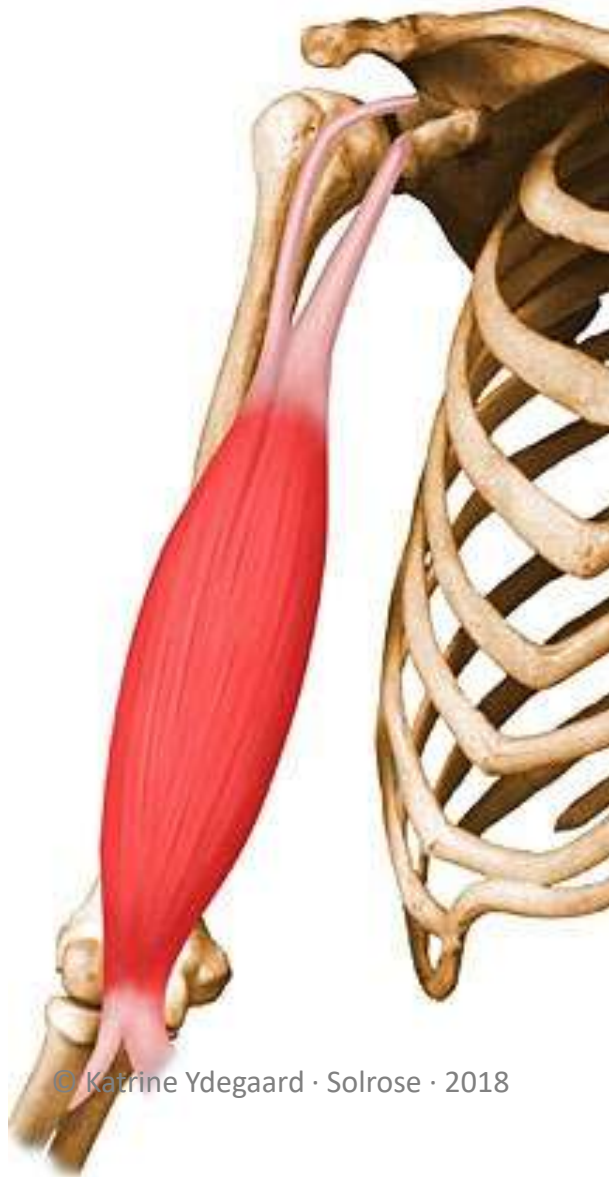

[musculus brachialis]



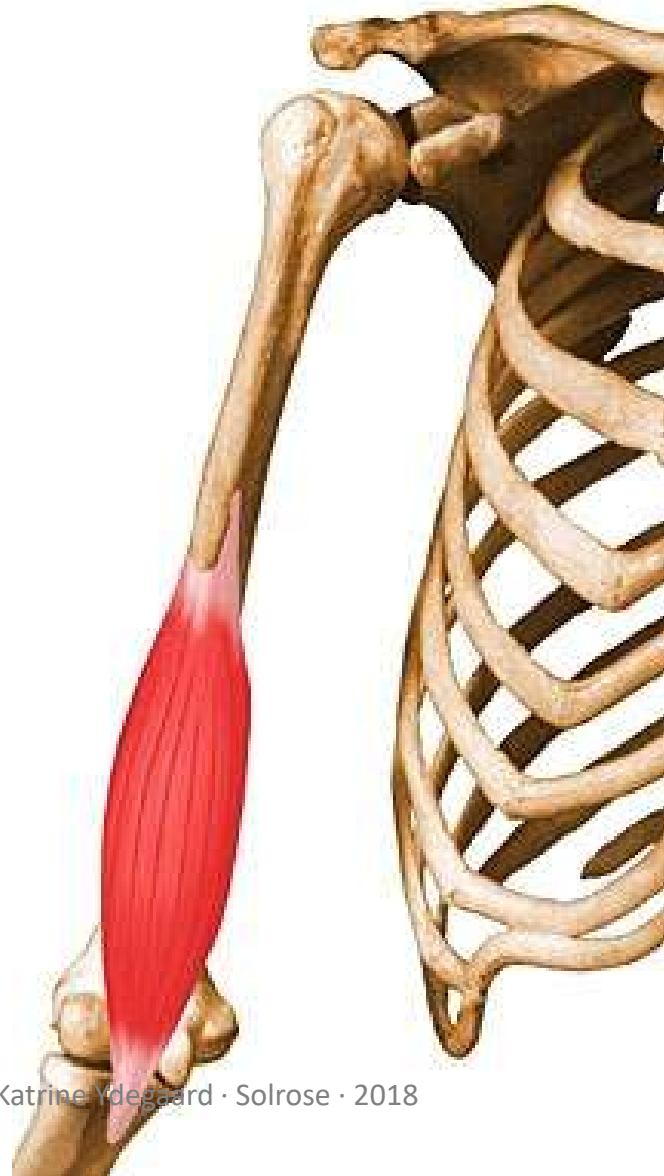

[musculus coracobrachialis]



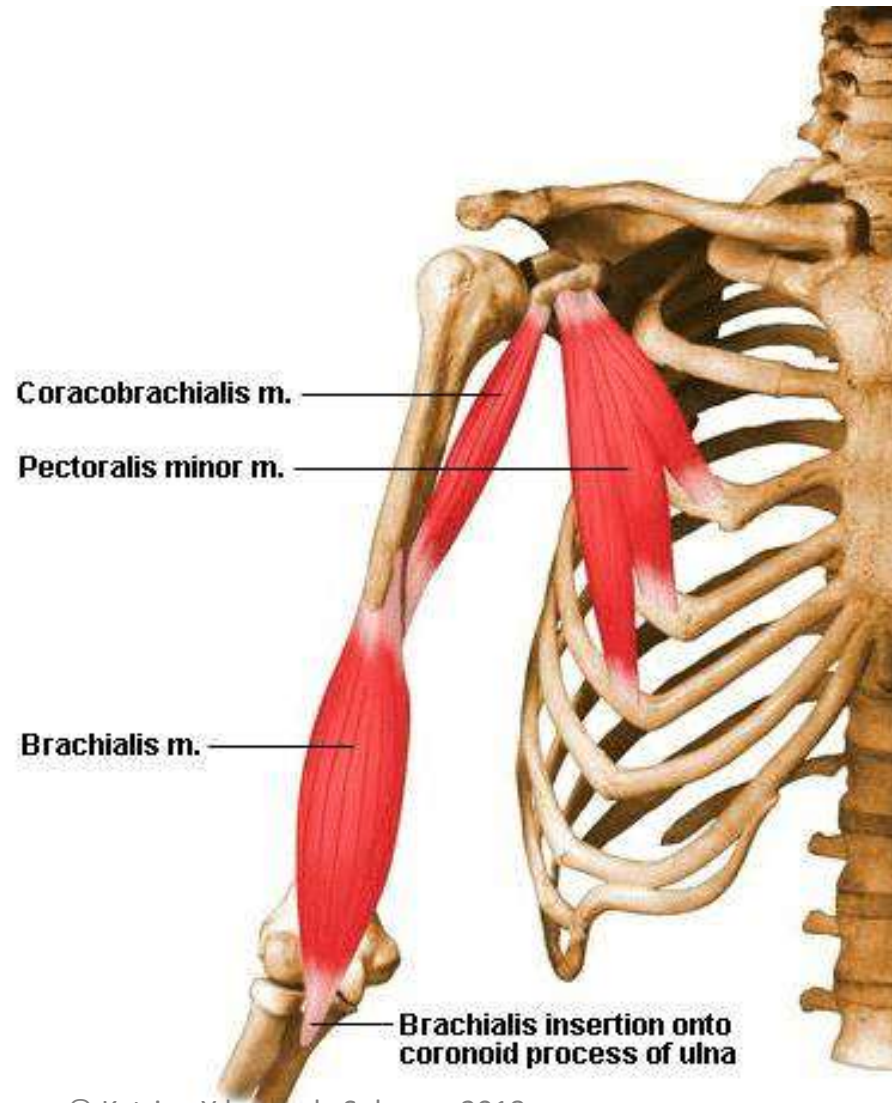

[musculus pronator teres]



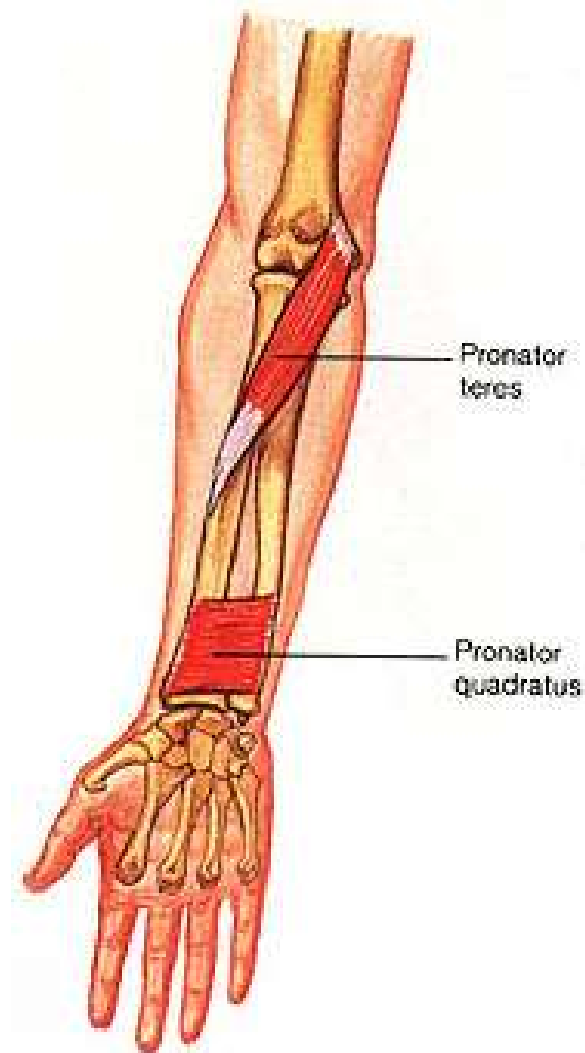

[musculus triceps brachii]



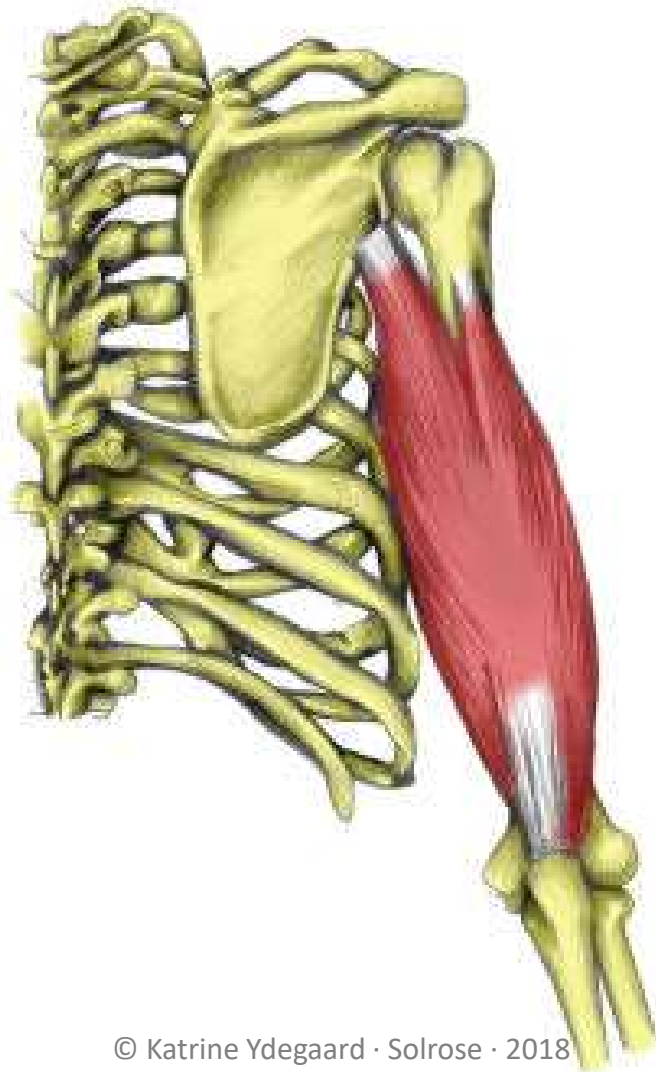

[musculus brachioradialis]

