[musculus quadratus lumborum]



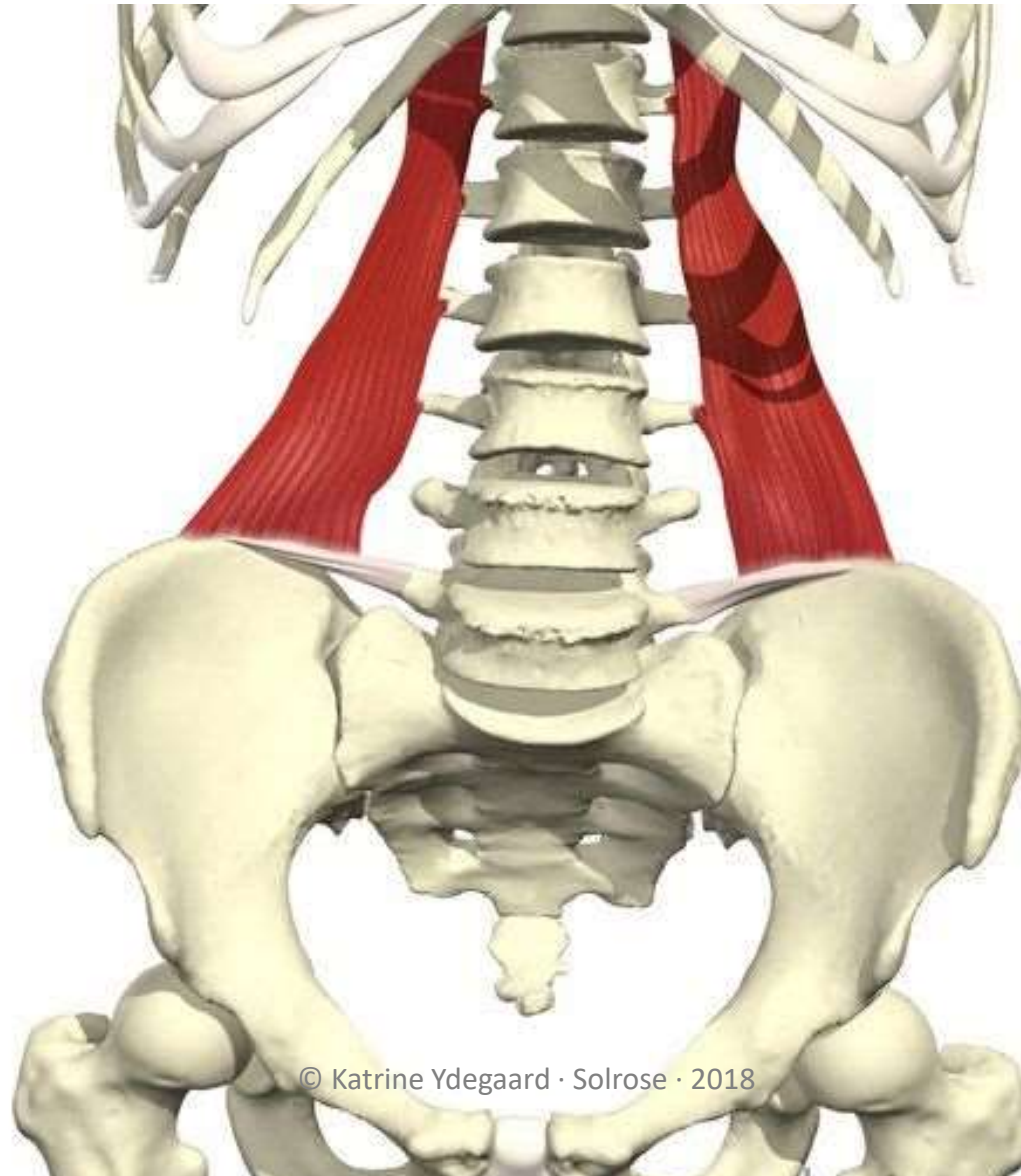

[musculus rectus abdominis]



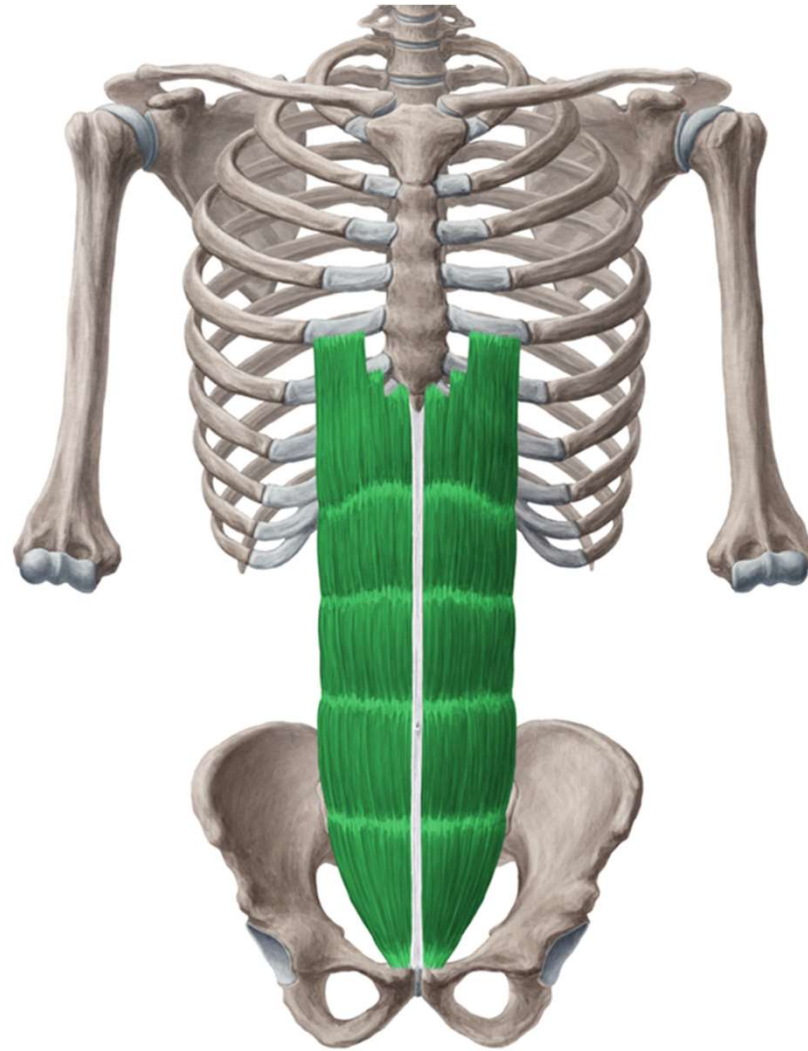

[musculus obliquus externus abdominis]



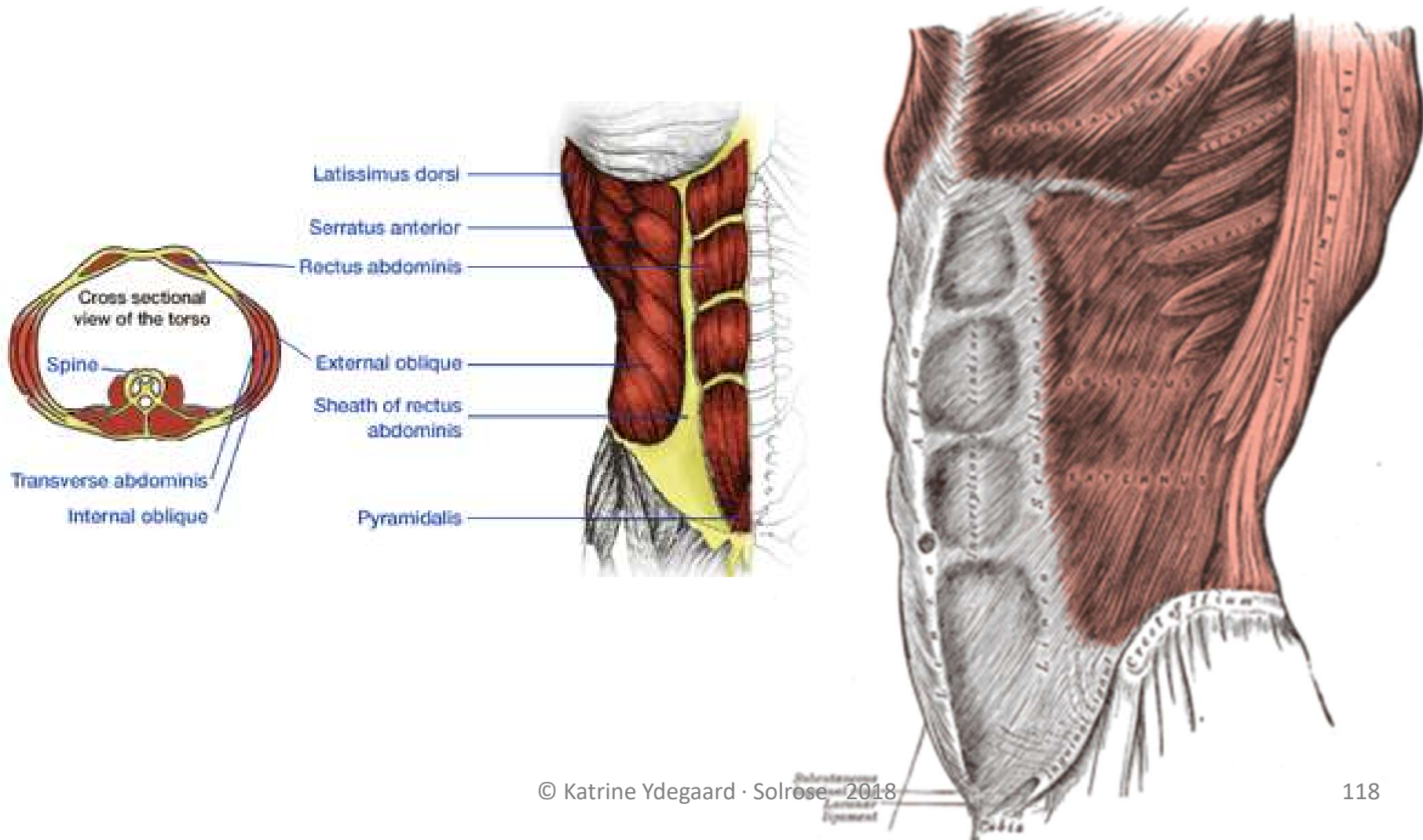

[musculus obliquus internus abdominis]



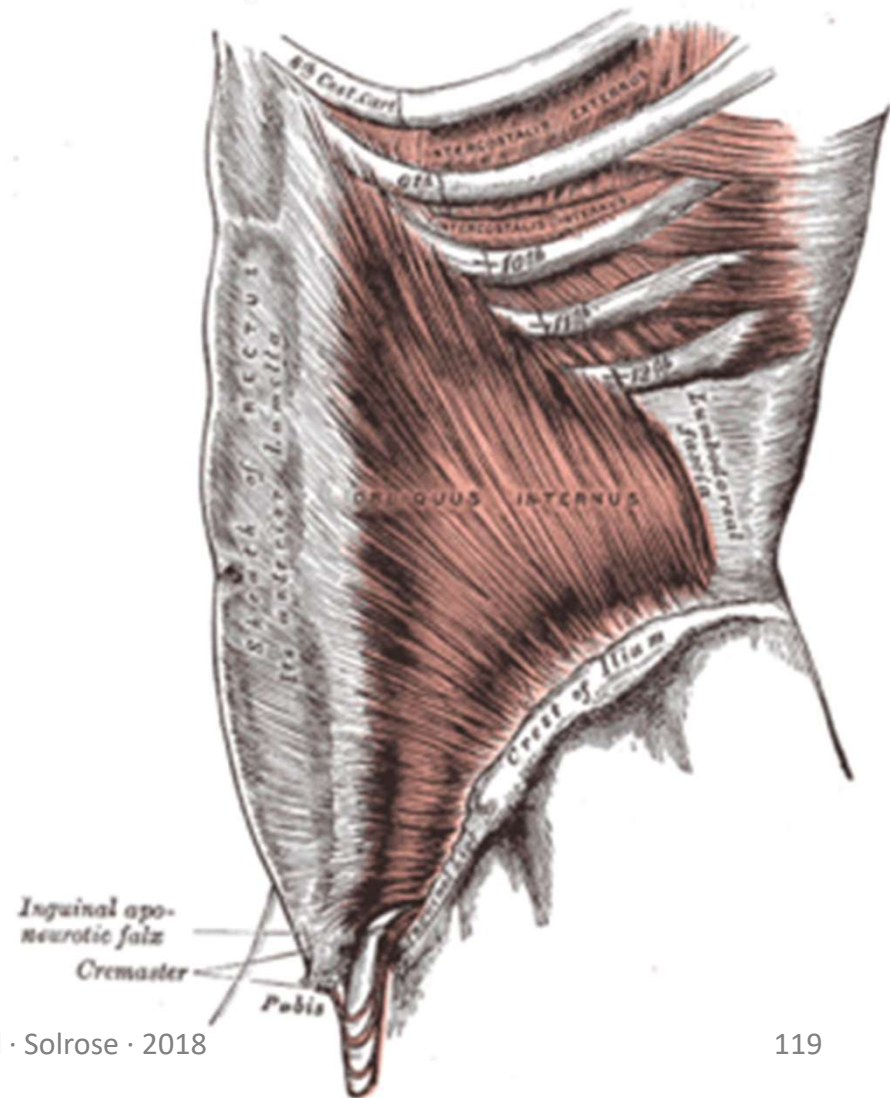

[musculus transversus abdominis]



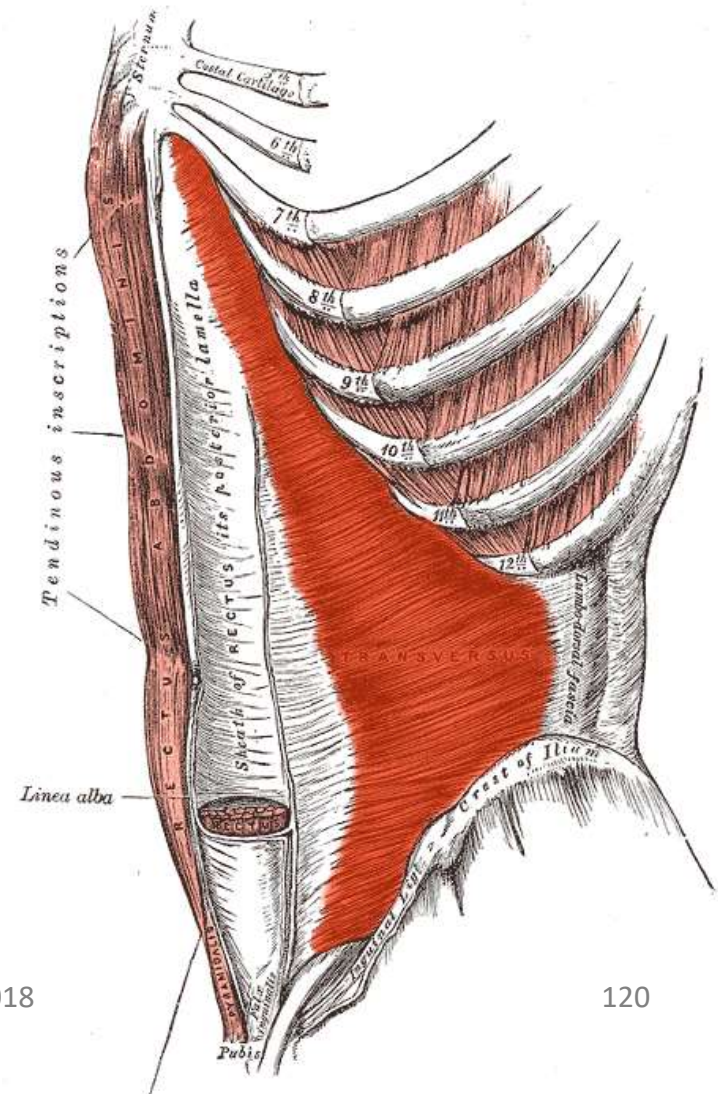

[mavemuskler]



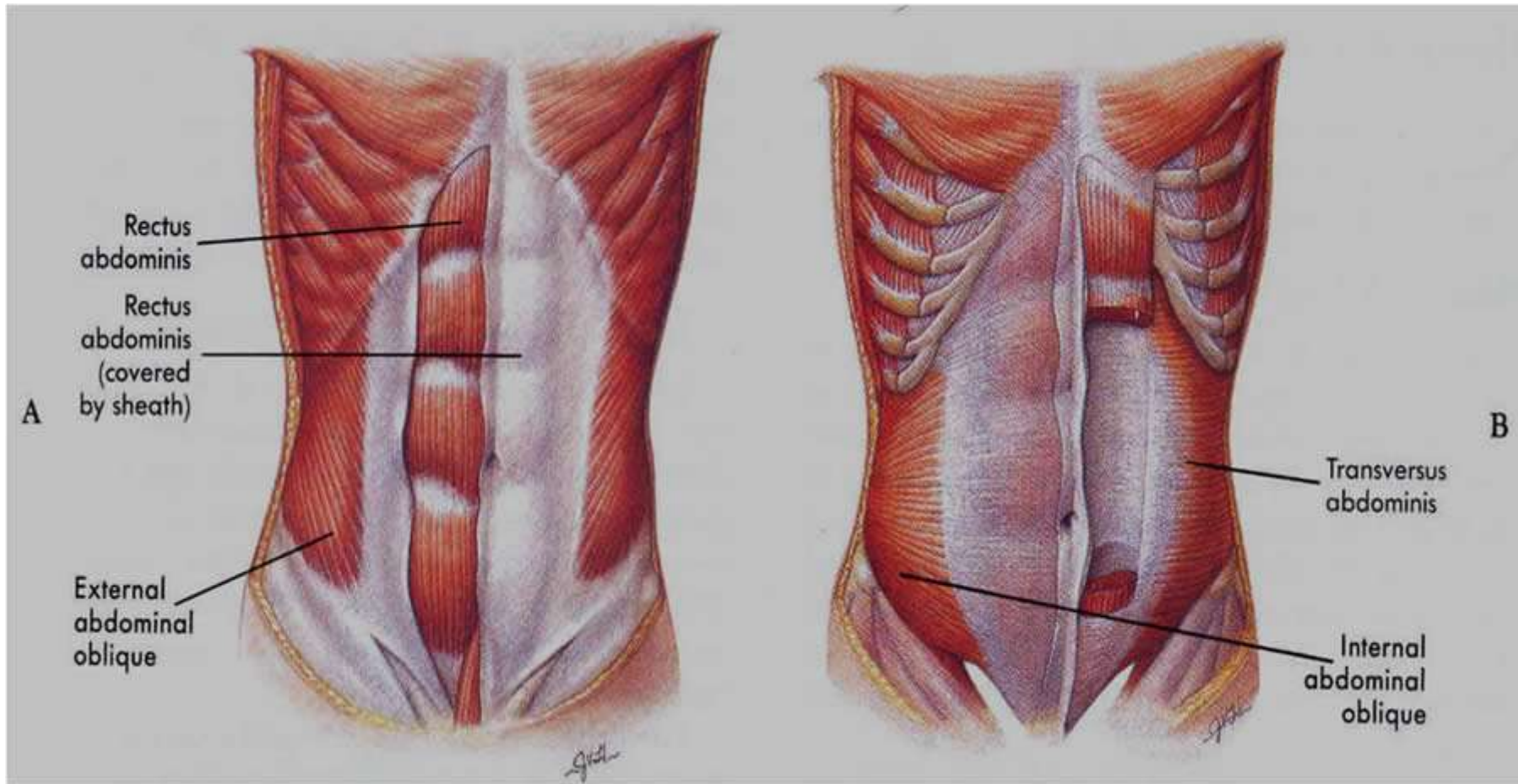

[mavemuskler]



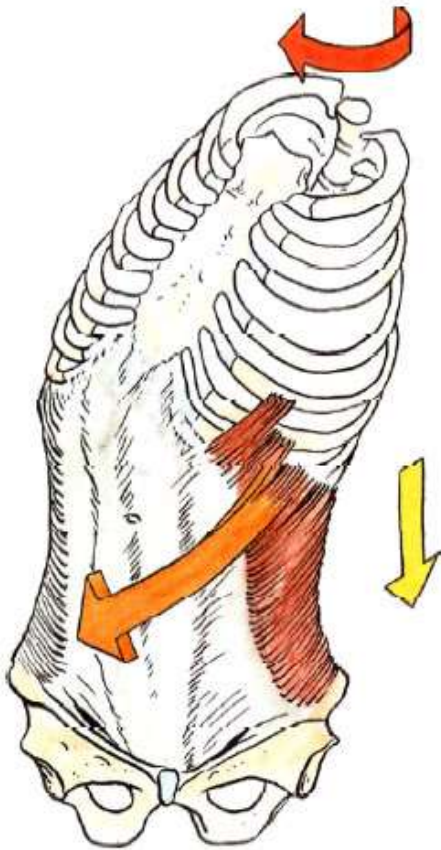

MUSCULUS OBLIQUUS EXTERNUS ABDOMINIS



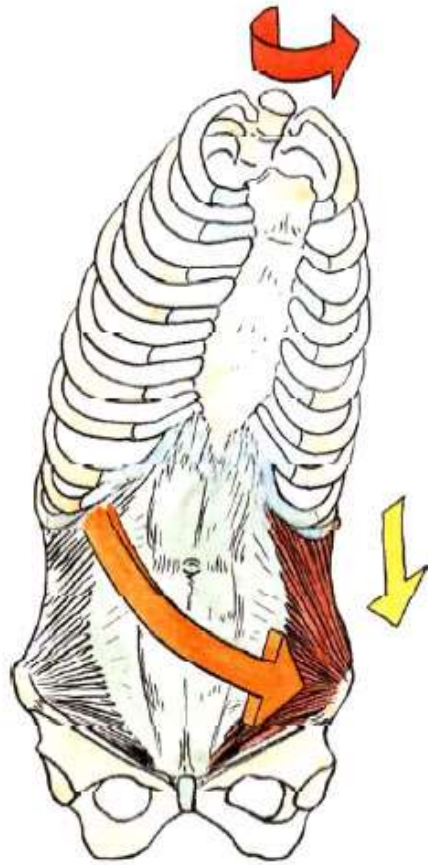

MUSCULUS OBLIQUUS INTERNUS ABDOMINIS



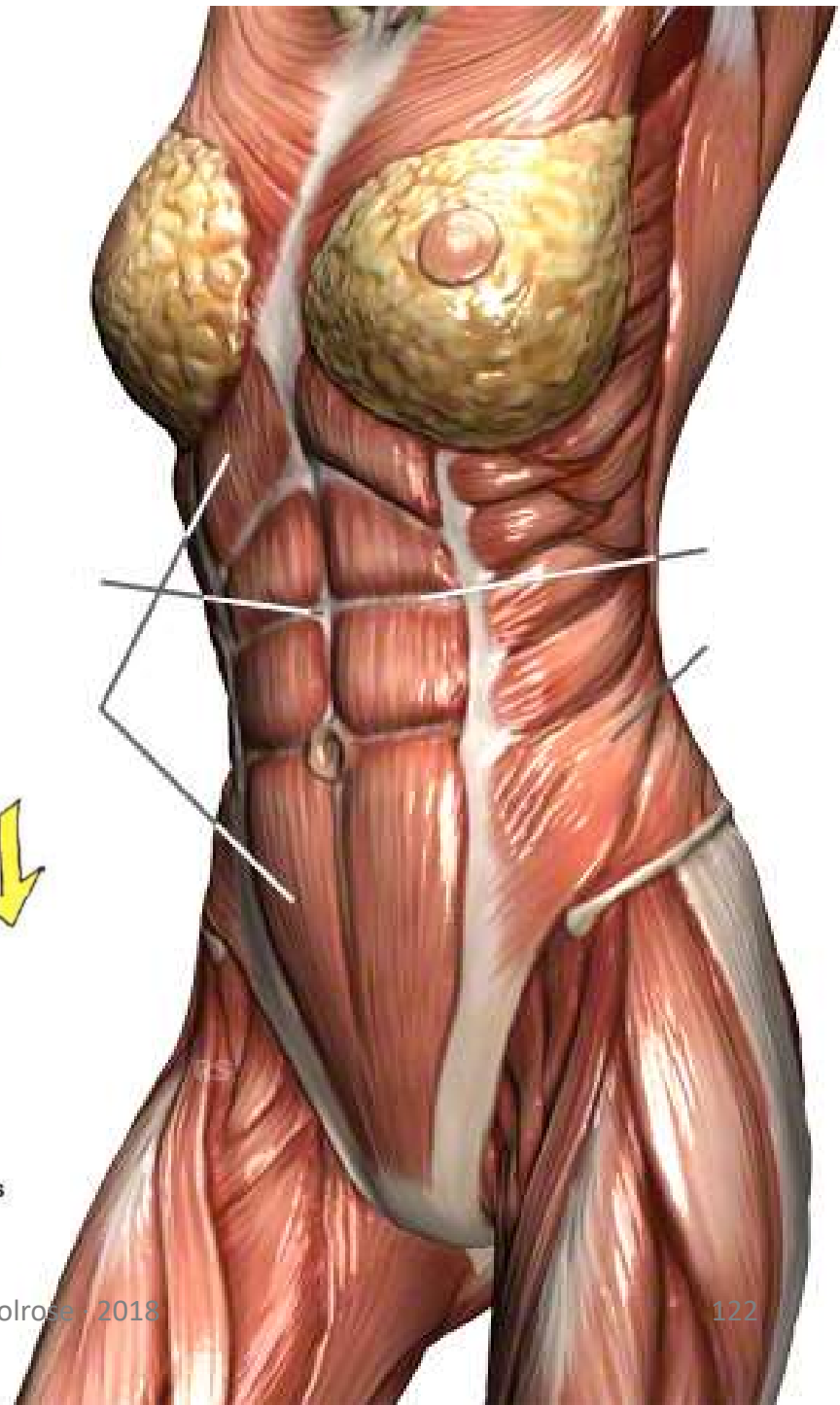

[hvad ser I her...?]



© Katrine Ydegaard · Solrose · 2018

123